

# Consolidation of massive bone allografts in limb-preserving operations for bone tumours

M. San Julian Aranguren, M. Leyes, G. Mora, and J. Cañadell

Dpto Cirugía Ortopédica y Traumatología, Clínica Universitaria, Universidad de Navarra, E-31080 Pamplona, Spain

## SUMMARY

This study analysed the influence of several factors affecting the consolidation time of 83 massive bone allografts in 79 patients with malignant bone tumours: osteosarcoma 57; Ewing's sarcoma 8; malignant fibrous histiocytoma 3; chondrosarcoma 4; fibrosarcoma 5; and giant cell tumours 2. The mean age of the patients was 19 years and the mean length of the allografts was 18 cm. The minimum follow up was for 12 months. The mean consolidation time for metaphyseal and diaphyseal osteotomies was 6.5 and 16 months respectively. Fifteen diaphyseal osteotomies required autologous cancellous grafting. There were 8 allograft fractures after consolidation. The following factors which might influence consolidation were analysed: age of the host and donor; allograft length and site; type of osteotomy and osteosynthesis; intra-arterial and systemic chemotherapy; intraoperative and external radiotherapy. In diaphyseal osteotomies there were statistically significant differences in consolidation time with the use of systemic chemotherapy, external radiotherapy and the recipient's age.

## RÉSUMÉ

Dans le present travail, est analysé le temps de consolidation et les facteurs qui ont pu l'influencer de 83 allogreffes corticospongieuses placées chez 79 patients affectés de tumeurs osseuses primitives malignes (57 ostéosarcomes, 8 sarcomes d'Ewing, 3 HFM, 4 chondrosarcomes, 5 fibrosarcomes et 2 TCG), traités par chirurgie conservatrice, avec un age compris entre 4 et 69 ans (ni = 19). La durée moyenne de consolidation fut 6.5 mois pour les ostéotomies métaphysaires, 16 pour les diaphysaires, avec 1 pseudarthrose métaphysaire et 7 diaphysaires. Quinze allogreffes ont eu besoin d'un apport de greffe autologue pour consolider et 8 eurent une fracture une fois consolidé. On a analysé les différents facteurs qui ont pu influencer la consolidation; âge du donneur et du receveur; longueur et localisation de rallogreffe, type d'ostéotomie et d'ostéosynthèse, chimiothérapie (intra-artérielle ou systémique) et radiothérapie (intraopératoire ou externe). Dans les ostéotomies diaphysaires, la chimiothérapie systémique ( $p < 0.05$ ), la radiothérapie externe ( $p < 0.01$ ) et l'age du receveur ( $p < 0.01$ ) retardent la consolidation.

## **INTRODUCTION**

En bloc resection of all macroscopic disease is necessary in the treatment of primary bone tumours, and the two main surgical procedures are amputation and limb-preserving reconstruction. The development of modern limb-preserving operations [1, 10, 11, 14, 24, 26, 44] has been helped by the introduction of new diagnostic methods [32], the widespread use of preoperative chemotherapy [4, 42, 43, 44], radiotherapy [6, 7, 8] and multiagent adjuvant chemotherapy [6, 7, 10, 18, 25, 29, 30, 32, 33, 35, 45].

Reconstructive surgery with massive allografts has been possible with the development of bone banks [2, 17] and provides a successful alternative to a prosthetic implant in young patients who have a long life expectancy. Allografts offer many advantages compared to metallic implants including joint reconstruction, incorporation of the graft to the host bone, and longevity [18]. There are, however, problems such as the cryopreservation of articular cartilage and articular denervation which may lead to a situation similar to neuropathic arthropathy when osteoarticular allografts are used [11].

Since 1987 we have used more than 150 massive allografts in the conservative management of malignant bone tumours. The purpose of this study is to analyse the factors which might influence the time for consolidation of these allografts.

## **PATIENTS AND METHODS**

We reviewed the first 100 allografts which we had used in limb-preserving operations for bone tumours. We excluded those tumours occurring in the axial skeleton, patients with less than one year's follow up and those who failed to attend. We included 83 allografts implanted in 79 patients; the allograft was removed because of infection in 4, and a second allograft implanted more than a year after the original operation. The histological diagnoses of the resected specimens are shown in Table 1.

Preoperative staging was made after conventional radiography, digitalised angiography, radionuclide scan, CT scan, MRI and biopsy, which was usually by percutaneous aspiration. We did not take into account Enneking's criteria [16] regarding intra- or extracompartmental involvement. Radiographs and a CT scan of the lungs were used to rule out metastases.

Allografts were removed under sterile conditions from cadavers following the guidelines of the American Association of Tissue Banks [17]. Laboratory tests included culture for anaerobic and aerobic bacteria, VDRL, B and C hepatitis and HIV.

En bloc resection, including the biopsy scar, was carried out for primary nonmetastatic tumours. The level of the osteotomy was determined by the intramedullary spread as shown by CT and MRI. Our safe margin was 5 cm and we performed intraoperative biopsy of the resected margins. Every patient was given prophylactic cephalosporin. Chemotherapy and radiotherapy was used in every case following the University Clinic of Navarra Cancer Protocol [42, 43], depending on the type of tumour. Table 2 shows the protocol for osteosarcoma. The disease-free survival with the protocol for osteosarcoma is 74.4% at 5 years and 70.3% at 10 years (Kaplan-Meier). Table 3 shows the antitumour treatment given.

The type of allograft depended on the involvement of the growth plate and the possibility of preserving the joint near the tumour. We implanted 35 endoprotheses into a fresh-frozen allograft (Fig. 1) and carried out 29 intercalary allografts, 15 osteoarticular allografts (Fig. 2a, b), and 4 arthrodeses with corticocancellous allografts.

The mean length of the allografts was 18 cm (range 4 to 42 cm) (Fig. 3 a, b). The mean age of the group was 19.6 years (range 4 to 69 years). The mean follow up was 33.7 months (range 12 to 82 months).

The follow up was at monthly intervals during the first year of systemic chemotherapy, with diagnostic studies being made to assess the local and systemic control of the disease. Subsequently, the follow up was 3 monthly for another year, and then every 6 months.

We studied the consolidation of 80 diaphyseal and 32 metaphyseal osteotomies (Table 4). Metaphyseal osteotomies were horizontal in all but one case, and several types of osteosynthesis were used including Kirschner wires, Ender nails, screws and staples (Table 5).

The ISOLS criteria were used to evaluate the consolidation results (Table 6). We considered the age of the host and donor, allograft length and location, type of osteotomy and osteosynthesis, infra-arterial and systemic chemotherapy, intraoperative and external radiotherapy. We used multi-variant statistical analysis with the Statview programme and the functional results were rated according to Mankin's classification [33].

## **RESULTS**

The mean consolidation time for metaphyseal osteotomies was 6.5 months and we did not find any statistically significant correlation with the factors we studied. There was only one malunion, in a patient in whom a tibial allograft was used in an ankle arthrodesis, which had no clinical significance. Consolidation was achieved in many cases with minimal osteosynthesis.

The mean consolidation time for diaphyseal osteotomies was 16 months. There were statistically significant differences with the use of systemic chemotherapy ( $p < 0.05$ ) and the use of external radiotherapy ( $p < 0.01$ ) with both factors delaying consolidation. The older the patient the worse was the influence on consolidation ( $p < 0.01$ ).

There were no statistically significant differences with the use of intra-arterial chemotherapy, intraoperative radiotherapy, the donor's age, the type of osteosynthesis (plates vs intramedullary devices), the type of osteotomy (horizontal vs oblique) or the type and site of the tumour.

Seven (8.7%) diaphyseal nonunions occurred. Further osteosynthesis and autogenous iliac bone grafting was needed in 15 diaphyseal osteotomies. Most of the osteosyntheses were with plates. In order to avoid a large implant some used in children were inadequate. There were 8 (9.6%) allograft fractures, 4 of which consolidated with conventional treatment.

## DISCUSSION

Metaphyseal osteotomies consolidated at a mean time of 6 months which is similar to Vander Griend's findings [49]. The mean consolidation time for diaphyseal osteotomies in his series was 9 months, but he did not give the criteria for determining consolidation, Mankin reported 18 months [30], and in our series the time was 16 months. Seventy-three out of 79 of our patients had chemotherapy, whereas in the other two series [30, 49] almost half the patients did not. We believe that chemotherapy plays an important part in delaying consolidation. We found statistically significant differences between those who had intensive adjuvant chemotherapy for a year after the operation and those who had not. Our finding is supported by data in other series [12, 13, 20, 31, 44]. Radiological changes have been seen in the long bones of patients who have had chemotherapy without irradiation [44], and Shinohara found that all grafted bone in patients receiving chemotherapy failed to heal primarily [46]. Glasser reported slowing of growth during the year of intensive chemotherapy given to children with osteosarcoma and Ewing's tumour [20]. Experimental studies have also proved that chemotherapeutic agents impair bone healing and that allogenic cortical bone grafts incorporate more slowly when chemotherapy is given [27, 52].

External radiation also delayed consolidation and ionising radiation is known to have a harmful effect on skeletal growth [15, 21, 23, 33, 46, 47, 48] which results from alterations of chondroblastic [21, 40] and periosteal activity [41]. Radiation also damages the small and medium blood vessels supplying nutrients to the bone, reducing the potential for healing [21]. Retardation of bone growth caused by irradiation is dose-dependent [5, 22, 36, 50]. Clinically measurable growth disturbance can be produced by doses below 500 cGy [5]. Computed tomographic-assisted planning systems and increasingly sophisticated therapy equipment may help to reduce the side effects of radiation.

Intra-arterial chemotherapy and intraoperative radiotherapy did not influence graft consolidation since both are given before the graft is implanted and do not cause sufficient soft tissue damage to delay bony healing.

Our incidence of nonunion was similar to that reported in other series [18, 30, 34, 35, 49]. Seven of 8 nonunions occurred at diaphyseal osteotomies. The routine addition of autogenous bone graft at the allograft-host junction has been advocated when the graft is implanted [3, 51], but we only used autogenous graft in patients with delayed consolidation to avoid morbidity from the donor site.

We thought that oblique osteotomies would heal more quickly than transverse due to the larger contact area [53]. However, we did not find any statistically significant difference in the consolidation time between the 2 types. We now only use an oblique osteotomy to avoid rotation when using non-locked intramedullary systems.

We prefer to use intramedullary devices for fixation as they allow weightbearing immediately after operation [28, 49] in contrast to plates. Plate fixation was associated with a higher incidence of fracture of the allograft [49] and with the need for further osteosynthesis, particularly in children when we used minimal fixation.

Some authors advise replacement after fracture through the shaft of the allograft because of the limited potential for healing of the graft, but we were able to achieve consolidation in these circumstances with conventional treatment, as has been reported by others [47].

## REFERENCES

1. Allho A, Karaharju E0, Korkala O, Lassonen EM, Holmstrom T, Muller C (1989) Allogenic garfs for bone tumors. *Acta Orthop Scand* 60: 143-147
2. Amillo S, Cara JA, Valentí JR (1990) Banco de tejidos del sistema musculoesquelético. Aplicaciones clínicas. *Rev Med Univ Navarra*, 227-234
3. Aro HT, Aho AJ (1993) Clinical use of bone allografts. *Ann Med* 25: 403-412
4. Bacci G, Picci P, Ruggieri P et al. (1990) Primary chemotherapy and delayed surgery (neoadjuvant chemotherapy) for osteosarcoma of the extremities. The Instituto Rizzoli experience in 127 patients treated preoperatively with methotrexate IV (high vs moderate doses) and cisplatinum IA. *Cancer* 65: 2539-2553
5. Bisgardt JD, Hunt HB (1936) Influence of roentgen rays and radium on epiphyseal growth of long bones. *Radiology* 26: 56
6. Calvo F, Abuchaibe O, Villas C, Cañadell J, Sierrasesúmaga L (1992) Ewing's sarcoma. In: Calvo F, Santos M, Brady LM (eds) *Intraoperative radiotherapy. Clinical experience and results*. Springer, Berlin Heidelberg New York, pp 99-102
7. Calvo F, Azinovic I, Amillo S, Cañadell J, Sierrasesúmaga L (1992) Osteosarcoma. In: Calvo F, Santos M, Brady LM (eds) *Intraoperative radiotherapy. Clinical experience and results*. Springer, Berlin Heidelberg New York, pp 103-108
8. Calvo F, Santos M, Azinovic I, Aristu JJ (1991) Radiotherapy in the multidisciplinary management of bone tu-mors. In: Cañadell J, Sierrasesúmaga L, Calvo F, Ganoza (eds) *Treatment of malignant bone tumors in children and adolescents*. Servicio de Publicaciones de la Universidad de Navarra SA, Pamplona
9. Campanacci M, Cervellati G (1975) Osteosarcoma. A re-view of 345 cases. *Ital J Orthop Traumatol* 1: 5-16
10. Cañadell J, Forriol F, Cara JA (1994) Removal of metaphyseal bone tumors with preservation of the epiphysis. Physeal distraction before excision. *J Bone Joint Surg [Br]* 76: 127-132
11. Delépine G, Delépine M (1988) Resultas préliminaire de 79 allograffes osseuses massives dans le traitement con-servateur des tumeurs malignes de l'adulte et de l'enfant. *Int Orthop* 12: 21-29
12. Delépine N, Delépine G, Hernigou PH, Desbois J (1989) Bone union of allografts and chemotherapy considerations about 55 consecutives cases. 5th International Symposium on Limb Salvage, St Malo
13. Dyck H, Malinin T, Mnaymneh W (1988) Massive allograft inplantation following radical resection of high grade tumours requiring neoadjuvant chemotherapy treatment. *Clin Orthop* 197: 88
14. Eckardt JJ, Eilber FR, Rosen G, Mirra JM, Dorey FJ, Ward WG, Kabo JM (1991) Endoprosthetic replacement for stage IIB osteosarcoma. *Clin Orthop* 270: 202-207

15. Engel D (1938) An experimental study of the action of radium on developing bones. *Br J Radiol* 11: 779
16. Enneking WF (1986) A system of staging musculoskeletal neoplasms. *Clin Orthop* 204: 9-16
17. Friedlander GE, Mankin H (1981) Bone banking: current methods and suggested guidelines. *AAOS Instr Course Lect* 30: 36-48
18. Gebhardt M, Flugstad D, Springfield D, Mankin H (1991) The use of bone allografts for limb salvage in highgrade extremity osteosarcoma. *Clin Orthop* 270: 181-196
19. Gehbart MC, Roth YF, Mankin HJ (1990) Osteoarticular allografts for reconstruction in the proximal part of the humerus after excision of a musculoskeletal tumor. *J Bone Joint Surg [Am]* 72: 334-345
20. Glasser DB, Duane K, Lane JM, Healey JH, Caparros-Sison B (1991) The effect of chemotherapy on growth in the skeletally immature individual. *Clin Orthop* 262: 93-107
21. Goldwein JW (1991) Effects of radiation therapy in skeletal growth in childhood. *Clin Orthop* 262: 101-107
22. Gonzales DG, Van Dijk JD (1983) Experimental studies on the response of growing bones to X-ray and neutron irradiation. *Int J Radiat Oncol Biol Phys* 9: 671
23. Guyuron B, Dagsy AP, Munro IR, Ross RB (1983) Effect of irradiation on facial growth: A 7 to 25 year follow-up. *Ann Plast Surg* 11: 423
24. Harris IE, Left AR, Gitelis S, Simon MA (1990) A comparison of function and walking efficiency in patients with aggressive tumors at the knee treated by above-the-knee amputation, knee arthrodesis or knee arthroplasty. *J Bone Joint Surg [Am]* 72: 1477-1483
25. Johnson ME, Mankin HJ (1991) Reconstruction after resections of tumors involving the proximal femur. *Orthop Clin North Am* 22: 87-103
26. Kenan S, Bloom N, Lewis MM (1991) Limbsparing surgery in skeletally immature patients with osteosarcoma: the use of an expansible prosthesis. *Clin Orthop* 270: 223 -231
27. Khoo DB (1992) The effect of chemotherapy on soft tissue and bone healing in the rabbit model. *Ann Acad Med Singapore*, 21: 217-221
28. Kohler R, Lorge F, Brunat-Mentigny M, Noyer D, Patricot L (1990) Massive bone allografts in children. *Int Orthop* 14: 249-253
29. Mankin HJ, Doppelt SH, Sullivan TR, Tomford WW (1983) Osteoarticular and intercalary allograft transplantation in the management of malignant tumors of bone. *Cancer* 50: 613-628
30. Mankin H, Springfield D, Gebhart M, Tomford W (1992) Current status of allografting for bone tumors. *Orthopedics* 15: 1147-1154
31. Mnaymneh W, Malinin T, Lackman R, Hornicek J, Ghandur-Mnaimneh L (1994) Massive distal femoral allografts after resection of bone tumors. *Clin Orthop* 303: 103 -115
32. Murphy WA (1991) Imaging bone tumors in 1990's. *Cancer* 67: 1169-1176
33. Neuhauser ED, Wittenborg MH, Berman LZ, Cohen J (1952) Irradiation effects on roentgen therapy on the growing spine. *Radiology* 59: 637
34. Ottolenghi CE (1972) Massive osteo and osteoarticular bone grafts: technique and results of 62 cases. *Clin Orthop* 87: 156-164

35. Panish FF (1973) Allograft replacement of all or part of the end of a long bone following excision of a tumor: report of twenty one cases. *J Bone Joint Surg [Am]* 55: 1-22
36. Philips RD, Kimmeldorf DF (1966) Age and dose dependence of bone growth retardation induced by X-irradiation. *Radiat Res* 27-384
37. Prober JC, Parker JR, Kaplan HS (1973) Growth retardation in children after megavoltage irradiation of the spine. *Cancer* 32: 634
38. Prober JC, Parker JR (1975) The effects of radiation therapy on bone growth. *Radiology* 114: 155
39. Rosen G, Caparros B, Niremberg A et al. (1981) Ewing's sarcoma: ten years experience with adjuvant chemotherapy. *Cancel.* 47: 2204-2013
40. Rubio P (1975) Radiation biology and radiation pathology syllabus. Chicago Illinois American College of Radiology
41. Rubio P, Duthie RB, Young LW (1962) The significance of scoliosis in post-irradiated Wilm's tumor and neuroblastoma. *Radiology* 79: 539
42. Sierrasesúmaga L, Antillón F, Cañadell J (1991) Treatment of Ewing's sarcoma. Protocol, description, applications and results. In: Cañadell J, Sierrasesúmaga I, Calvo F, Ganoza (eds) *Treatment of malignant bone tumors in children and adolescents.* Servicio de Publicaciones de la Universidad de Navarra SA, Pamplona
43. Sierrasesúmaga I, Antillón F, Cañadell J (1991) Treatment of Osteosarcoma. Protocol, description, applications and results. In: Cañadell J, Sierrasesúmaga I, Calvo F, Ganoza (eds) *Treatment of malignant bone tumors in children and adolescents.* Servicio de Publicaciones de la Universidad de Navarra SA, Pamplona
44. Silverman EN (1948) The skeletal lesions in leukemia: clinical and roentgenographic observations in 103 infants and children, with a review of the literature. *Am J Radiol* 59: 818
45. Simon MA, Aschliman M, Thomas N, Mankin H (1986) Limb-salvage treatment versus amputation for osteosarcoma of the distal end of the femur. *J Bone Joint Surg [Am]* 69: 1331-1337
46. Sinohara N, Sumida S, Masuda S (1990) Bone allografts after segmental resection of tumours. *Int Orthop* 14: 273-276
47. Thompson RC, Pickvance EA, Garry D (1993) Fractures in large-segment allografts. *J Bone Joint Surg [Am]* 75: 1663-1673
48. Tomford WW, Tohongphasuk J, Mankin JH, Feraro MJ (1990) Frozen musculoskeletal allografts: A study of the clinical incidence and causes of infection associated with their use. *J Bone Joint Surg [Am]* 72: 1137-1141
49. Vander Griend R (1994) The effect of internal fixation on the healing of large allografts. *J Bone Joint Surg [Am]* 76: 657-664
50. Whitehouse WM, Lampe I (1953) Osseous damage in irradiation of renal tumours in infancy and childhood. *Am J Radiol* 70: 721
51. Wong JW, Shih CH (1993) Allograft transplantation in aggressive or malignant bone tumors. *Clin Orthop* 297: 203-209
52. Zart DJ, Miya L, Wolff DA, Mackley JT, Stevenson S (1993) The effects of cisplatin on the incorporation of fresh syngenic and frozen allogenic cortical bone grafts. *J Orthop Res* 11: 240-249
53. Zatsepin ST, Burdygin VN (1994) Replacement of the distal femur and proximal tibia with frozen allografts. *Clin Orthop* 303: 95-102

<b>Table 1. Histological diagnosis</b>	
<b>Histological diagnosis</b>	<b>No.</b>
Osteosarcoma	
Osteoblastic	36
Chondroblastic	11
Fibroblastic	6
Telangiectasic	2
Parosteal	2
Ewing's sarcoma	8
Fibrosarcoma of bone	5
Chondrosarcoma	4
Malignant fibrous histiocytoma of bone	3
Aggressive giant cell tumour	2
Total	79

<b>Table 2. Therapeutic protocol for osteosarcoma in our Department</b>
<p>1. Neoadjuvant chemotherapy:</p> <p>  CDPP: 40 mg/m<sup>2</sup>IAx3 days, every 3 weeks for 3 cycles</p> <p>  ADR: 30 mg/m<sup>2</sup>IVx2 days, every 3 weeks for 3 cycles</p> <p>  MTX: 8 mg/m<sup>2</sup>IV/days 7, 14, 29 and 36</p>
<p>2. Surgery</p>
<p>3. Postoperative chemotherapy (9 to 12 months): MTX, CDPP, ADR, bleomycin, actinomycin D, cyclophosphamide and vincristine</p>

<b>Table 3. Antitumour therapy</b>	
Systemic chemotherapy	73
External radiotherapy	24
Intraoperative radiotherapy	53
Intra-arterial chemotherapy	57



<b>Table 4</b>	
Allografts	83
Patients	79
Metaphyseal osteotomy only	3
Diaphyseal osteotomy only (TKR, some osteoarticular allografts, etc)	51
Metaphyseal and diaphyseal osteotomy (intercalary allografts)	29

<b>Table 5. Diaphyseal osteotomies and osteosynthesis</b>	
Osteotomy	
Horizontal	46
Oblique	34
Osteosynthesis	
Plates	42
Intramedullary	38

<b>Table 6. ISOLS criteria for the fusion of allografts</b>
Excellent: fusion with osteotomy line not visible
Good: fusion > 75% with osteotomy line still visible
Fair: fusion 25-75%
Poor: no evidence of callus or fusion <25%



**Figure 1.** An endoprosthesis has been inserted into a fresh frozen allograft of the right distal femur with excellent consolidation.



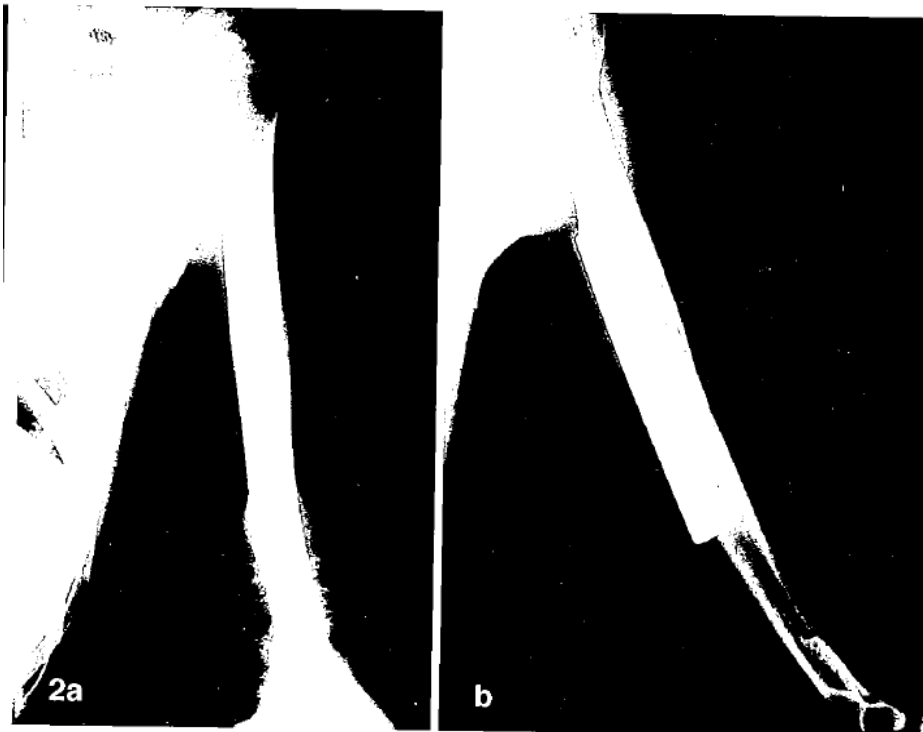

**Figure 2. a** Osteosarcoma of the distal end of the humerus. **b** Osteoarticular allograft of the elbow with a perforation for muscle attachment. Consolidation was at 3 months which was the fastest in the series.



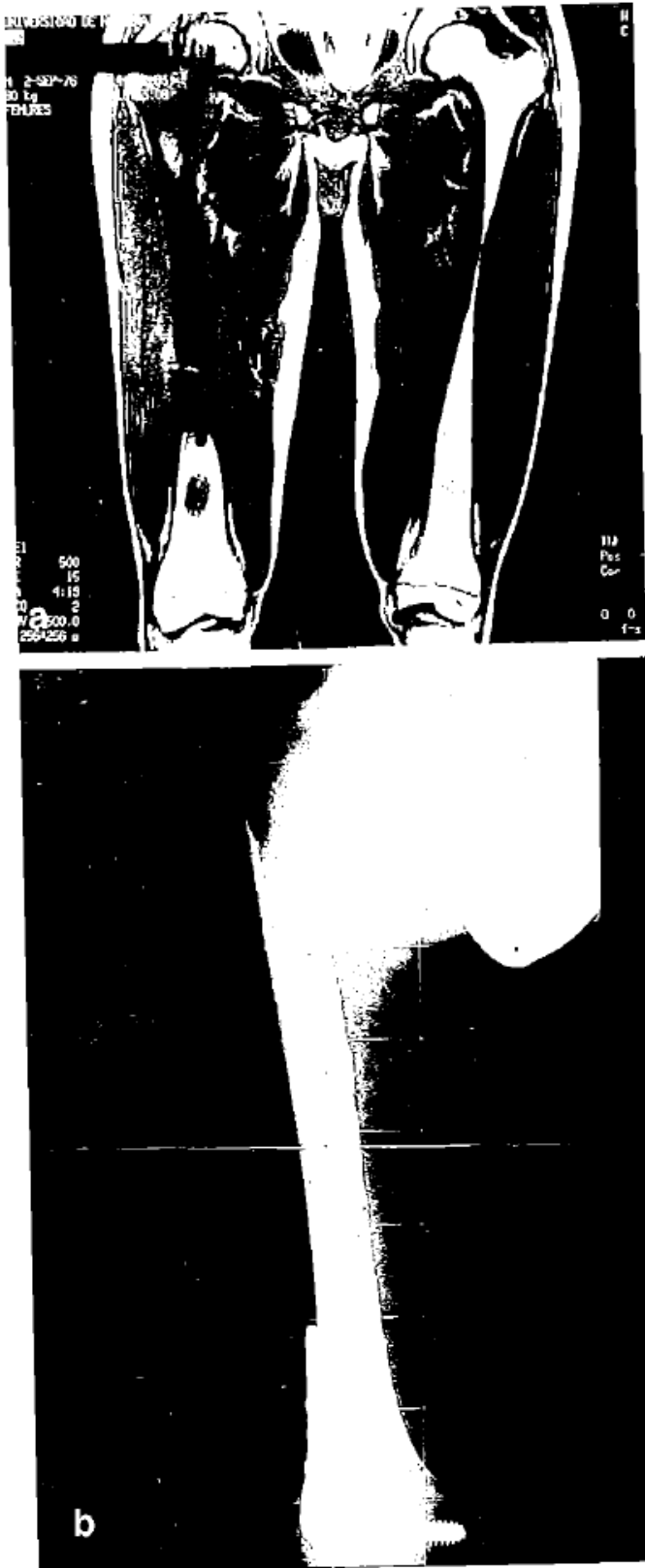

**Figure 3.** **a** Osteosarcoma involving almost the whole of the right femur with a skip metastasis in the distal metaphysis. **b** An osteoarticular allograft 42 cm long (the longest in the series) was inserted from the proximal epiphysis to the distal metaphysis. Consolidation of the metaphyseal osteotomy occurred in 6 months.